AIS PennHIP

(877) 727-6800 www.antechimagingservices.com

PennHIP Report

Owner's Copy

Referring Veterinarian: Dr Marianna Burnett
Email: miburnett@ucdavis.edu

Clinic Name: Orangevale Veterinary Hospital
Clinic Address: 6248 Main Ave #D
Orangevale, CA 95662
Phone: (916) 987-2055
Fax:(916) 987-2052

Patient Information

Client: Spencer, Becky
Patient Name: Visso
Reg. Name: Visso Del Velino Sirente
PennHIP Num: 114878
Species: Canine
Date of Birth: 14 Feb 2016
Sex: Male
Date of Study: 23 Jan 2018
Date of Report: 24 Jan 2018

Tattoo Num:
Patient ID: Visso
Registration Num: ZZM5908G
Microchip Num: 380260042944985
Breed: MAREMMA SHEEPDOG
Age: 23 months
Weight: 101 lbs/45.8 kgs
Date Submitted: 23 Jan 2018

Findings

Distraction Index (DI): Right DI = 0.28, Left DI = 0.28.
Osteoarthritis (OA): No radiographic evidence of OA for either hip.
Cavitation/Other Findings: None.

Interpretation

Distraction Index (DI): The laxity ranking is based on the hip with the greater laxity (larger DI). In this case the DI used is 0.28.
OA Risk Category: The DI is less than or equal to 0.30. This patient is at minimal risk for hip OA.
Distraction Index Chart:

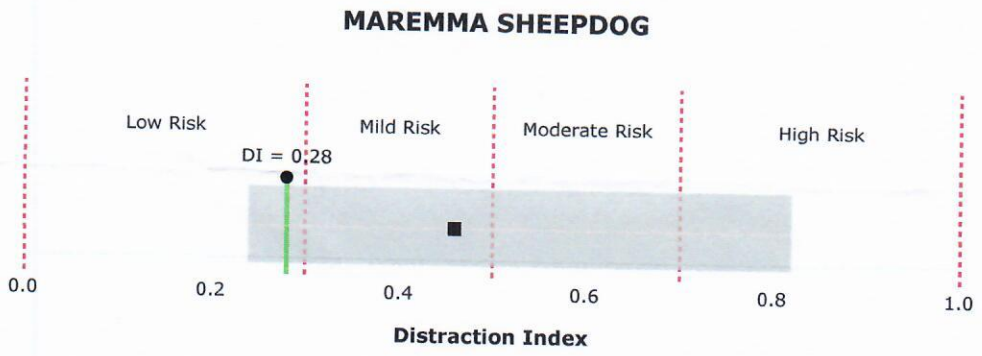

Breed Statistics: This interpretation is based on a cross-section of 56 canine patients of the MAREMMA SHEEPDOG breed in the AIS PennHIP database. The gray strip represents the central 90% range of DIs (0.24 - 0.82) for the breed. The breed average DI is 0.46 (solid square). The patient DI is the solid circle (0.28).
Summary: The degree of laxity (DI = 0.28) falls within the central 90% range of DIs for the breed. This amount of hip laxity places hip at a minimal risk to develop hip OA. No radiographic evidence of OA for either hip.
Interpretation and Recommendations: No OA/Minimal Risk: Unlikely to show radiographic evidence of hip OA; even more unlikely to develop clinical signs of hip dysplasia. **Recommendations**: Normal to strenuous activity is permitted. Keep lean: try to maintain BCS at 5/9 for a longer and healthier life.
Breeding Recommendations: Please Consult the PennHIP Manual.